

AS114206 Higher Diploma in Rehabilitation Services
AS114206J · 復康服務高級文憑

**HHS3190M Human Physiology &
Functional Anatomy in Rehabilitation Services**
HHS3190MJ 復康服務之人體生理學及功能性解剖學

Lecture 講授課

L1

Terminology for anatomy
解剖學術語

Lecturer : Fion Yeung (HHS3190M)
講師 : Shan Li (HHS 3190MJ)

AY2627

Outline 大綱

- Introduction to Anatomy 解剖學導論
- Anatomy Terminology 解剖學術語

Introduction to Anatomy 解剖學導論

Anatomy 解剖學

- The science of the structures & functions of the body
身體結構和功能的科學

Anatomical Position 解剖位置

- Standing erect 直立
- Head, eyes, and toes directed anteriorly/ forward
頭部、眼睛和腳趾向前
- Upper limb by the sides with palms facing anteriorly
上肢在兩側，手掌朝前方
- Lower limb close together with feet parallel & toes directed anteriorly
下肢併攏，雙腳掌平行，腳趾向前

Body Planes 身體平面 / Planes of Motion 運動平面



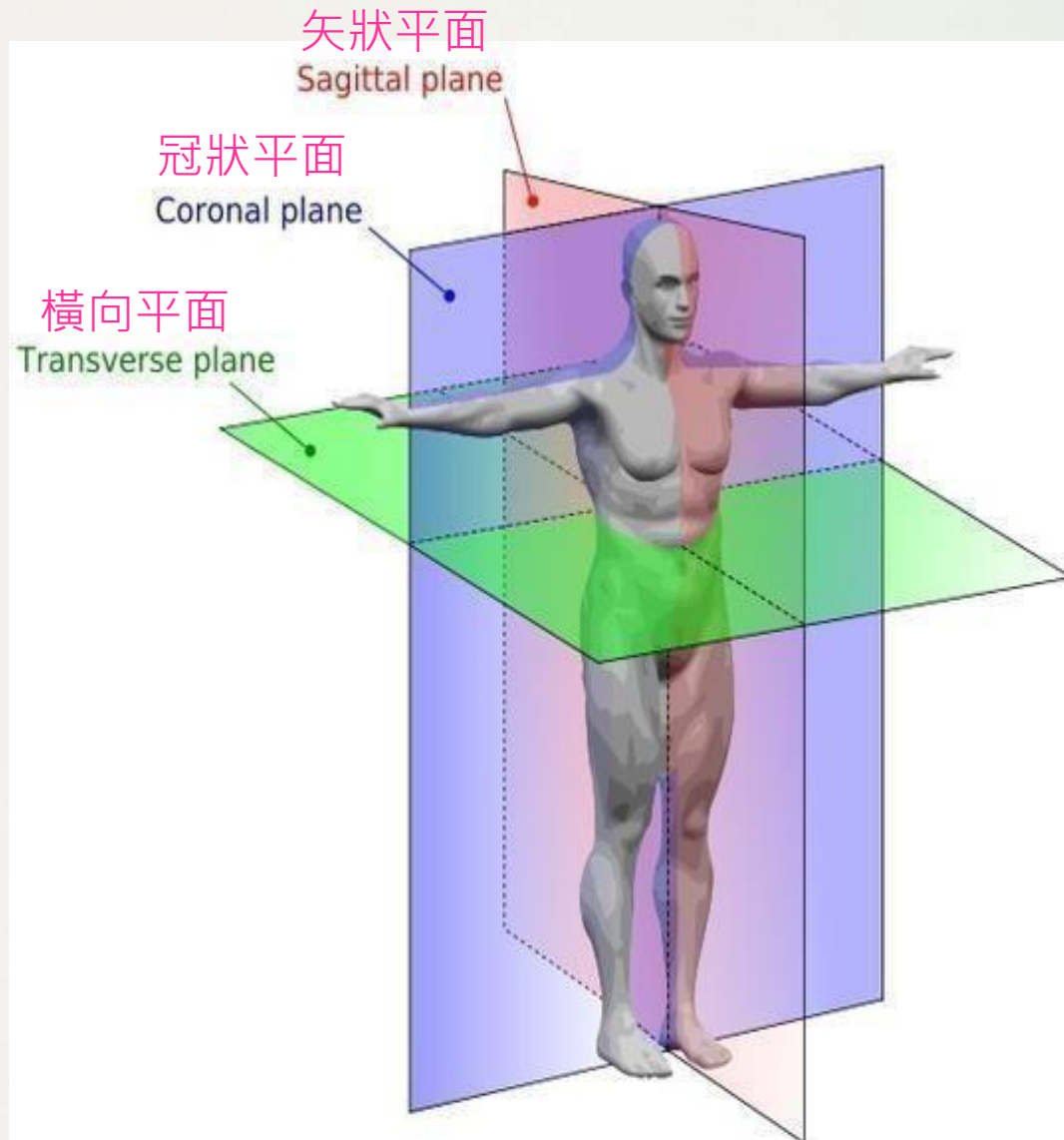

Source of Figure: Internet 圖源：互聯網

** Imaginary Planes 虛構的平面

Sagittal Plane divide body
into **RIGHT & LEFT**
矢狀平面將身體分為右半和左半

Coronal Plane divide body
into **FRONT & BACK**
冠狀平面將身體分為前部和後部

Transverse Plane divide
body into Upper body &
Lower body
橫向平面將身體分為上半身和下半身

Terminology Related to Positions

與位置相關的術語

Anterior 前部:

The **front** portion of the body 身體的**前部**

Posterior 後部:

The **back / behind** portion of the body 身體的**背/後部**

Hand 手

- Palmar 手掌 & Dorsal 手背

Foot 腳

- Plantar 腳掌 & Dorsal 足/腳背

Trunk 軀體

- Ventral 腹部/面
- Dorsal 背部/面

Terminology Related to Positions

與位置相關的術語

Describe the relative distances from the roots of limbs
描述與四肢根部的相對距離

Proximal 近端

- towards an attached base of limb
朝向附著的肢體根部

Distal 遠端

- away from an attached base of limb
遠離附著的肢體根部
- eg. Arm & forearm 例如手臂和前臂

Term術語	Definition定義	Term術語	Definition定義
Superior上部	Toward upper part of a structure; above 朝向結構的上部;以上	Proximal近的	Closer to the origin of the body part 更接近身體部位的原點
Inferior下部	Toward lower part of a structure; below 朝向結構的下部;以下	Distal遠的	Away from the origin of body part 遠離身體部位的原點
Ventral腹部	Toward the front of body 朝向身體前部	Superficial表淺的	Toward the body surface 朝向體表
Dorsal背部	Toward the back of body 朝向身體後部	Internal內部	Toward the deeper part of a structure 朝向結構的更深部分
Medial中間	Toward the midline of body 朝向身體中線	External外部	Toward the outer part of a structure 朝向結構的外部
Lateral側面	Away from midline of body 遠離身體中線		

Terminology Related to Positions

與位置相關的術語

Ipsilateral 同側

- refers to the **same side** of the body 指身體的**同一側**

Bilateral 雙側

- **paired structures in both right & left sides** 左右兩側的**成對結構**

Contralateral 對側

- refers to **opposite sides** of the body 指身體的**相對兩側**

Supine 仰臥

- **lying face upward** 面朝上躺著

Prone 俯臥

- **lying face downward** 面朝下躺著

Terminology Related to Movements

與動作相關的術語

Flexion 屈曲 - F, Flex

- Joint bending movement takes place in a **sagittal plane**
發生在**矢狀平面**上的關節彎曲活動
- decreasing in joint angle** 關節角度減小

Extension 伸展 - Ext

- movement along **sagittal plane** that **straighten the joint** with **increasing in joint angle**.
沿**矢狀平面**伸直關節的活動，使關節角度增加

Lateral flexion 側屈 - LF

- Movement of the trunk in the **coronal plane**
軀幹在**冠狀平面**上的活動

Terminology Related to Movements

與動作相關的術語

Abduction 外展 - Abd

- The limb moving **away** from **midline** of the body, along the **coronal plane** 肢體沿冠狀平面從身體中線向外移動

Adduction 內收 - Add

- The limb moving **towards body** in the **coronal plane** 肢體沿冠狀平面向身體移動

Rotation 旋轉 - Rot

- Turning of a bone along its longitudinal axis 骨骼沿其縱軸旋轉

Terminology Related to Movements

與動作相關的術語

Medial/ Internal rotation 內旋 - MR/ IR

- Movement that results in the **anterior surface** of the body part **facing medially**
導致身體部位前表面朝向中間的動作

Lateral/ External Rotation 外旋 - LR/ ER

- Movement that results in the **anterior surface** of the body part **facing laterally**
導致身體部位前表面朝向側面的動作

Circumduction 環轉

- Joint movement that combines **Flexion, Abduction, Extension** and **Adduction** sequentially
依次結合屈曲、外展、伸展和內收的關節運動
- Hip: <https://youtu.be/5J8lmhectY4?si=kUkniLG6wDCvjyyP>

Terminology Related to Movements

與動作相關的術語

Pronation 旋前

- Medial rotation of forearm in such manner that palm of hand faces posteriorly 前臂內旋，使手掌朝後

Supination 旋後

- Lateral rotation of forearm from pronated position, with palm of hand faces anteriorly 前臂從旋前位置向外旋轉，使手掌面朝前方

**** movement of radius over the ulna 橈骨移向尺骨上**

Elbow

<https://youtu.be/PNWRcx6ZYKg?si=3rNVtKZ6Gwg5mxcW>

Opposition 對掌

- Movement at saddle joint between metacarpal I and the trapezium

第一掌骨與斜方骨之間的鞍關節的動作

Terminology Related to Movements

與動作相關的術語

Dorsiflexion 背屈 – DF

Movement at sagittal plane, lifting foot that dorsum approaches the shin.

矢狀平面的動作，抬起腳背接近脛骨

Plantarflexion 蹠屈 – PF

movement at sagittal plane, depressing foot.

矢狀平面的動作，下壓腳部。

Inversion 內翻- Inv

movement of foot so the sole turns medially

腳部的動作，使腳底轉向中間

Eversion 外翻- Ever

movement of foot so the sole faces laterally

腳部的運動，使腳底朝向側面

Ankle <https://youtu.be/ViRsbvnL6uQ?si=BnoIPNo6pbg0GbiQ>

Terminology Related to Movements

與動作相關的術語

Elevation 提高

- **Lifting** body part **superiorly** 向上提高身體部位

Depression 下沉

- **Moving** body part **inferiorly**
向下移動身體部位

Protraction 前伸

- **Non-angular anterior** movements in **transverse plane**.
橫向平面上的無角度向前動作

Retraction 後收

- **Non-angular posterior** movements in **transverse plane**.
橫向平面上的無角度向後動作

Scapula <https://youtu.be/rRIz6oOA0Vs?si=RoXp8s8hkbGgsAXE>

Terminologies related to Bone Markings

與骨骼標記相關的術語

Condyle 髁

- rounded articular projection (e.g. femoral condyle), articulates with corresponding fossa
關節位置的圓形突起（例如 股骨髁），與相應的關節窩相對

Epicondyle 上髁

- eminence superior to a condyle 髁上方之隆起

Crest 嵴

- narrow ridge of bone, usually prominent (e.g. iliac crest)
狹窄的骨脊，通常突出（例如 髂嵴）

Malleolus 踝

- rounded prominence (e.g. lateral malleolus)
圓形突起（例如 外踝）

Terminologies related to Bone Markings

與骨骼標記相關的術語

Spine 棘

- **Thorn-like process**(e.g. scapula spine)/**sharp, slender** often **pointed projection** (e.g. spinous process)
棘狀突（如肩胛岡）/**銳利、細長**而通常**尖的突起**（如棘突）

Tubercle 結節

- **Small rounded process/ projection** 小而圓的突起
e.g. greater tubercle of the humerus 例如 肱骨大結節

Tuberosity 粗隆

- **Large rounded elevation** e.g. tibial tuberosity
大的圓形隆起，例如脛骨粗隆

Trochanter 轉子

- **Large blunt elevation, irregular shape process**
大而鈍的隆起，不規則的形狀的突起
e.g. greater trochanter of femur 例如：股骨大轉子

References

- 梅盛平, & 徐国昌. (2022). 正常人体结构学. 重庆大学电子音像出版社有限公司.
- 周华, & 杨向群 (2022). 人体解剖生理学(第8版). 人民卫生出版社.
- 管又飞, 罗自强, & 薛明明主编. 医学生理学(第5版). (2024). 北京大学医学出版社.
- 中华人民共和国国家卫生健康委员会. 常用临床医学名词. (2023).
<http://www.nhc.gov.cn/yzygj/s7659/202403/bdb6d9140b734323b49c9764deba8c45.shtml>
- Marieb, E.N., Hoehn, K. (2018) Human Anatomy & Physiology (11th ed.). Pearson International ed.
- Martini, F. H. (2017). Fundamentals of Anatomy and Physiology (11th ed.). England: Pearson Benjamin Cummings.
- Olson, T.R., Pawlina Woichiech (2015) A.D.A.M. Student Atlas of Anatomy (2nd ed.) Cambridge University Press. <https://doi.org/10.1017/CBO9780511800160>
- Snell, R.S. (2007) Clinical Anatomy by Systems. Lippincott Williams & Wilkins